Ear, Nose and Throat Section

Atrophic Rhinitis Presenting with Ethmoidal Mucocele: A Case Report

MANJUNATH DANDINARASAIAH¹, JYOTIRMAY HEGDE², SRINISH G³, BIJIRAJ V V⁴, PRAJNA L. SALIAN⁵

ABSTRACT

Atrophic rhinitis (AR) is a chronic debilitating nasal mucosal disease predominantly prevalent in tropical countries. In the present case a 70-year-old female presented with a swelling in the right medial canthal area for six months and had features of Atrophic rhinitis with large septal perforation leading to saddle nose deformity. Computed tomography pictures were suggestive of ethmoidal mucocele and was later decompressed endoscopically. The sequelae and complications of AR like nasal septal perforation, saddle nose deformity, chronic rhinosinusitis (CRS), local and systemic spread of infection, atrophic pharyngitis, laryngitis, dacryocystitis and nasal myiasis have been reported in literature. To the best of our knowledge, this is the first reported case of AR presenting with ethmoidal mucocele. A case of AR with CRS is to be treated with caution as it can lead to complications as it is often neglected.

Keywords: Atrophic rhinitis, Mucocele

CASE REPORT

A 70-year-old female presented to the Ear, Nose and Throat (ENT) Department with a swelling in the area of the right medial canthus for six months [Table/Fig-1]. It was insidious in onset and gradually progressed over six months. It was not painful and there was no history of watering from the eye or alteration in the vision. The patient had foul smelling nasal discharge, crusting in the nose and loss of smell for more than 10-years. There was associated external nasal deformity since five years. Patient had not received any treatment for the same.

On examination a swelling measuring 2.5x2 cm was visualised in the area of the right medial canthus. It was firm in consistency, nontender and nonfluctuant. Saddle nose deformity was noticed. Anterior rhinoscopy revealed roomy nasal cavities with a large septal perforation involving both anterior and posterior parts of the nasal septum. There was atrophy of lateral wall of nose bilaterally associated with crusts in nasal cavity. The ocular movements were normal. On diagnostic nasal endoscopy a diffuse bulge was noticed in the anterior part of the right middle meatus.

A computed tomographic (CT) scan of the paranasal sinuses revealed well-defined, non enhancing fluid dense lesion in the right anterior ethmoidal region extending laterally into the right orbit with the destruction of the lamina papyracea, [Table/Fig-2]. The right eye ball was displaced laterally. There was opacification in bilateral frontal, ethmoidal and maxillary sinuses and left sphenoid sinus.

Based on clinical and radiological findings a diagnosis of ethmoidal mucocele was made. It was decompressed endoscopically under general anesthesia. About 3 to 4 cc of yellow coloured pus was drained and the cavity was marsupialised. Immediate reduction in the size of the swelling was visualised intraoperatively [Table/Fig-3]. Biopsy from the nasal mucosa was taken in the same sitting which revealed features suggestive of AR. The pus and the core culture of the tissue yielded *Klebsiella ozaenae*. There was no recurrence in swelling at the end of three months of follow-up.

DISCUSSION

We are reporting the present case at the best of our knowledge, AR presenting with ethmoidal mucocele has not been reported in the literature so far.

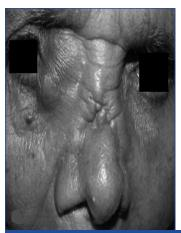

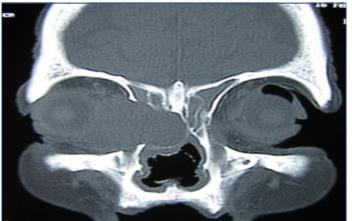

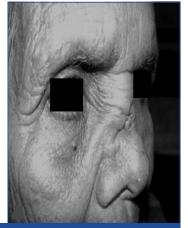

[Table/Fig-1]: Pre-operative photograph of Ethmoidal mucocele and Saddle nose deformity [Table/Fig-2]: Post-operative photograph at the end of three months [Table/Fig-3]: CT Paranasal sinuses - Coronal cut

The destruction of the nasal bone and cartilage predominantly occurs in severe cases of AR which if left untreated, eventually leads to septal perforation and saddle nose deformity. Whether the CRS is the cause or an effect of AR is not known, but is an association which is well established [1].

Mucocele is an accumulation of the products of secretion, desquamation and inflammation within the paranasal sinus, with distention of the walls of the sinus [2].

Mucoceles of the paranasal sinuses are well-known complication of CRS in adults [3]. They arise more frequently at the level of frontal and ethmoidal sinuses while being less frequent within the sphenoid and maxillary sinuses [4]. The presence of CRS in the present case probably might have led to the formation of ethmoidal mucocele. Every ethmoidal cell may be a starting point for the mucocele formation which presses the surrounding lamellae. Anterior ethmoidal mucoceles are more common. The oculo-orbital symptoms which commonly occur are diplopia, chemosis and external displacement of eye ball.

In tropical countries, it is believed that the sinus surgeries for CRS in cases of AR can further aggravate the disease. This has led to the adoption of conservative treatment as a preferred modality over surgical management. Cases of Primary AR with evidence of obvious infections like cloudy sinus images, presence of mucopus

in the sinuses and positive culture for *Klebsiella ozaenae*, had good recoveries following *endoscopic* sinus surgery (ESS). Candidate selection is a critical factor for the success of ESS in AR [5]. Hence it is imperative to consider surgical line of management for CRS whenever indicated.

The surgeon has to be aware of the possibility of performing Endoscopic sinus surgery in cases of Atrophic rhinitis associated with CRS in order to prevent the complications.

CONCLUSION

The presence of associated CRS has to be kept in mind while treating a case of AR. If neglected, CRS can lead to an array of complications. Hence it is important to manage CRS appropriately in every case of AR.

REFERENCES

- [1] Dutt SN, Kameswaran M. The aetiology and management of atrophic rhinitis. J Laryngol Otol. 2005; 119(11):843-52.
- [2] Evans C. Aetiology and treatment of fronto-ethmoidalmucocele. J Laryngol Otol. 1981; 95: 361-75.
- [3] Guttenplan MD, Wetmore RF.Paranasal sinus mucocele in cystic fibrosis. Clin Pediatr (Phila). 1989; 28(9):429-30.
- [4] Conboy PJ, Jones NS. The place of endoscopic sinus surgery in the treatment of paranasal sinus mucoceles. Clin Otolaryngol. 2003;28(3): 207-10.
- [5] Fang SY, Jin YT. Application of endoscopic sinus surgery to primary atrophic rhinitis? A clinical trial. *Rhinology*. 1998;36(3):122-7.

PARTICULARS OF CONTRIBUTORS:

- 1. Assistant Professor, Department of ENT, Karnataka Institute of Medical Sciences, Hubli, Karnataka, India.
- 2. Assistant Professor, Department of ENT, SDM Medical College and Hospital, Sattur, Dharwad, Karnataka, India.
- 3. Assistant Professor, Department of ENT, Sree Mookambika Institute of Medical Sciences, Kulasekhram, Kanyakumari, Tamil Nadu India.
- 4. Junior Resident, Department of ENT, Karnataka Institute of Medical Sciences, Hubli, Karnataka, India.
- 5. Junior Resident, Department of ENT, Karnataka Institute of Medical Sciences, Hubli, Karnataka, India.

NAME, ADDRESS, E-MAIL ID OF THE CORRESPONDING AUTHOR:

Dr. Manjunath Dandinarasaiah,

Block No.11, KIMS GO QRTS, KIMS Campus, Vidyanagar, Hubli, Karnataka- 580022, India. Phone: 9900520748, E-mail: drmanjud@gmail.com

FINANCIAL OR OTHER COMPETING INTERESTS: None.

Date of Submission: Jun 11, 2013 Date of Peer Review: Apr 04, 2014 Date of Acceptance: Apr 19, 2014 Date of Publishing: Jun 20, 2014